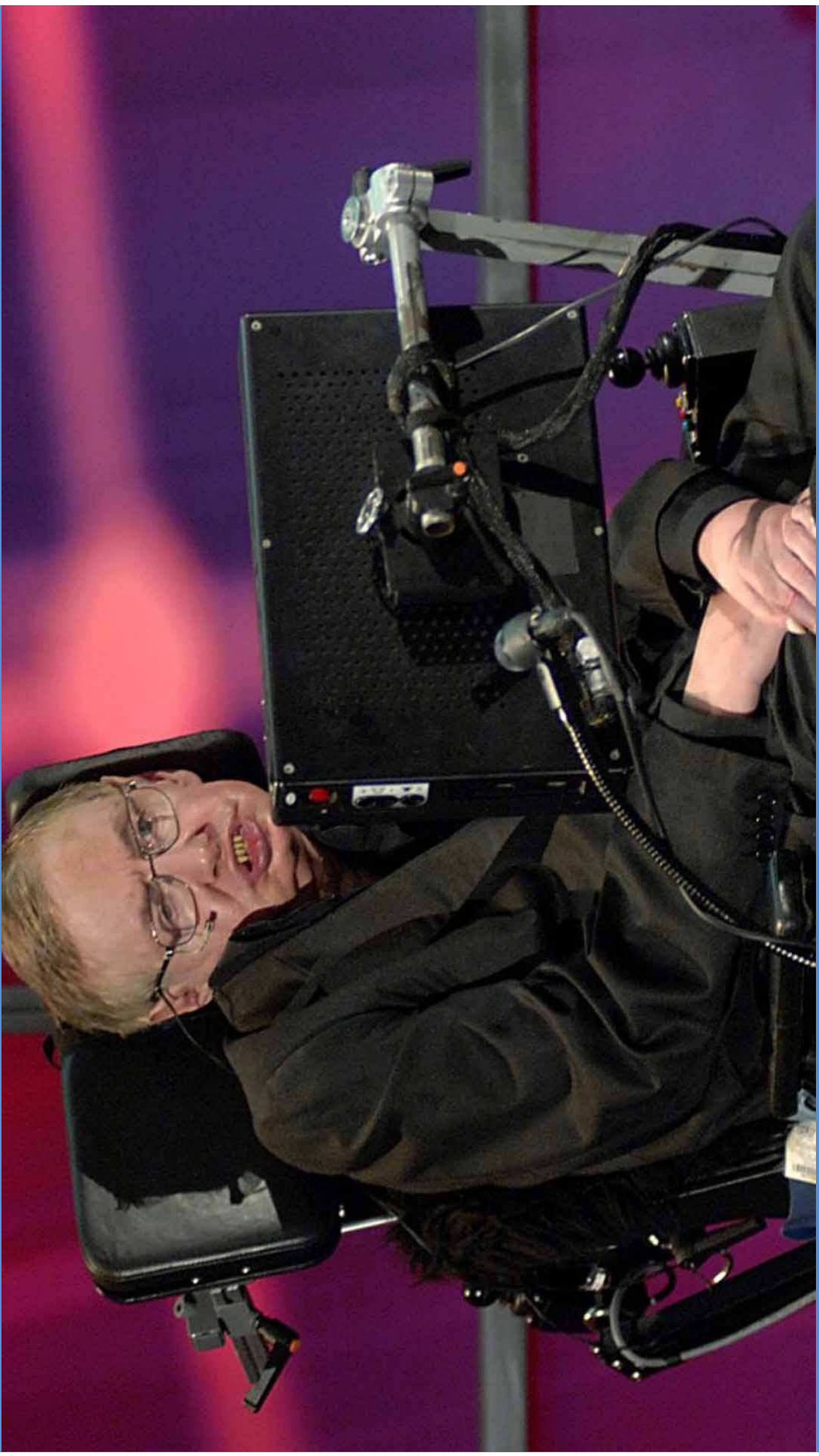
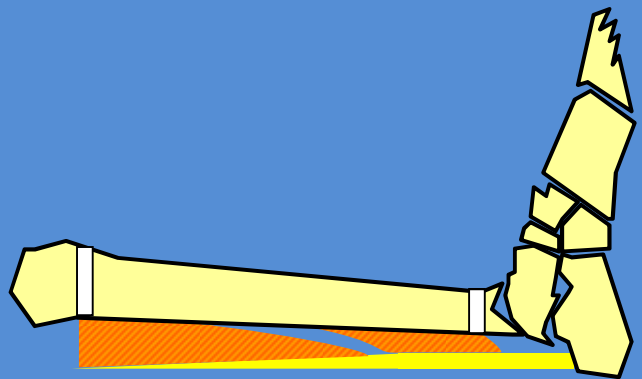
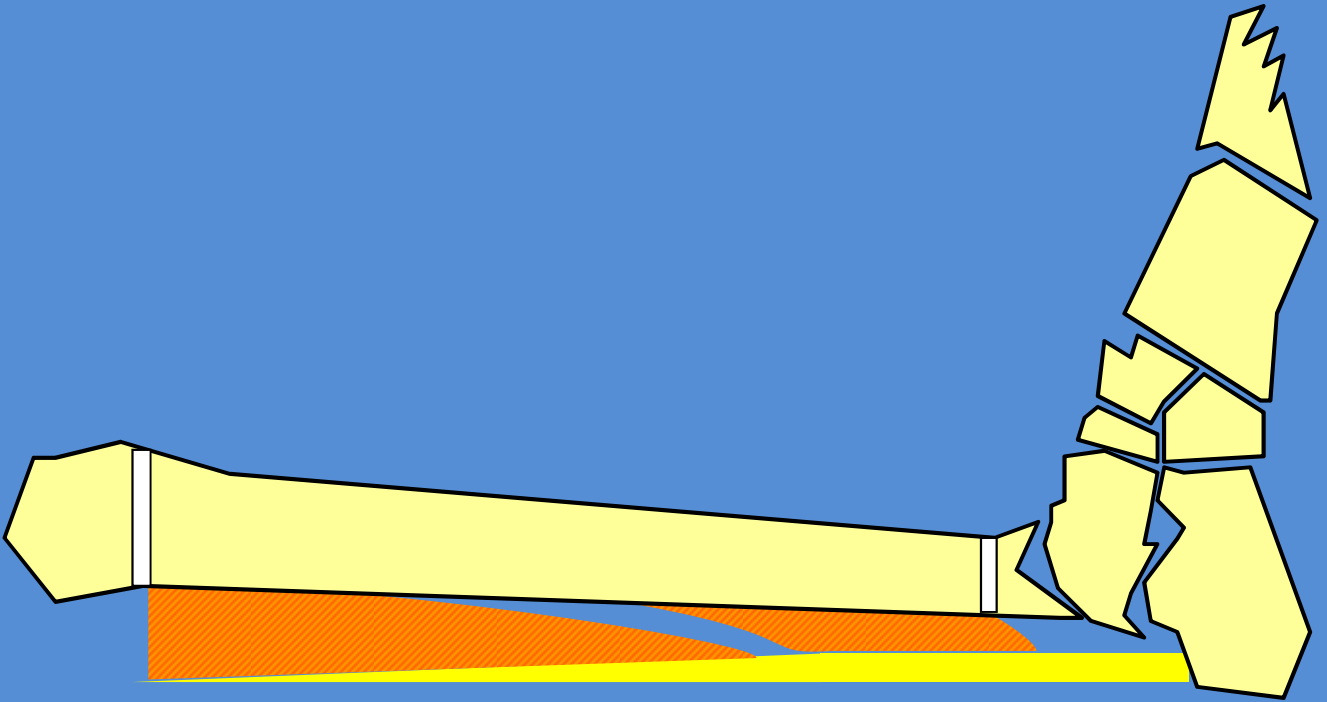
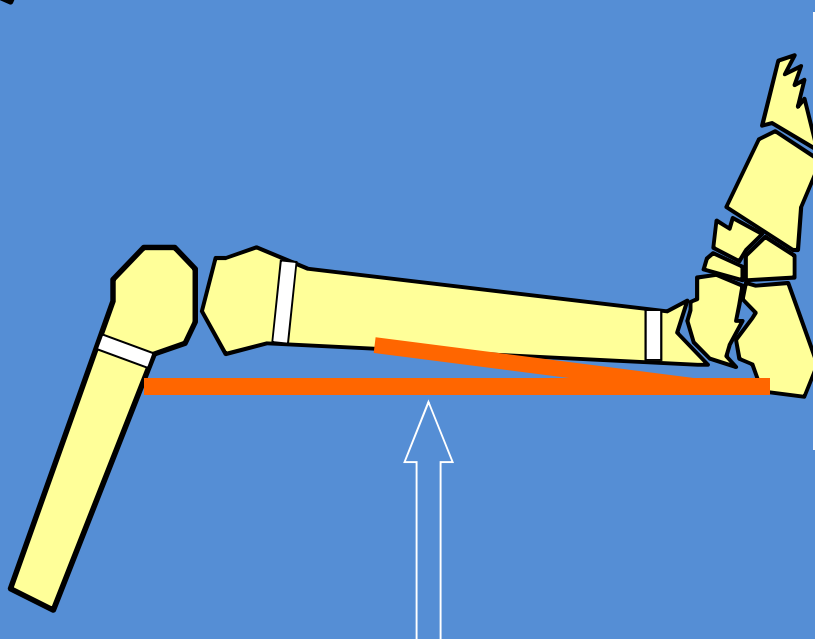
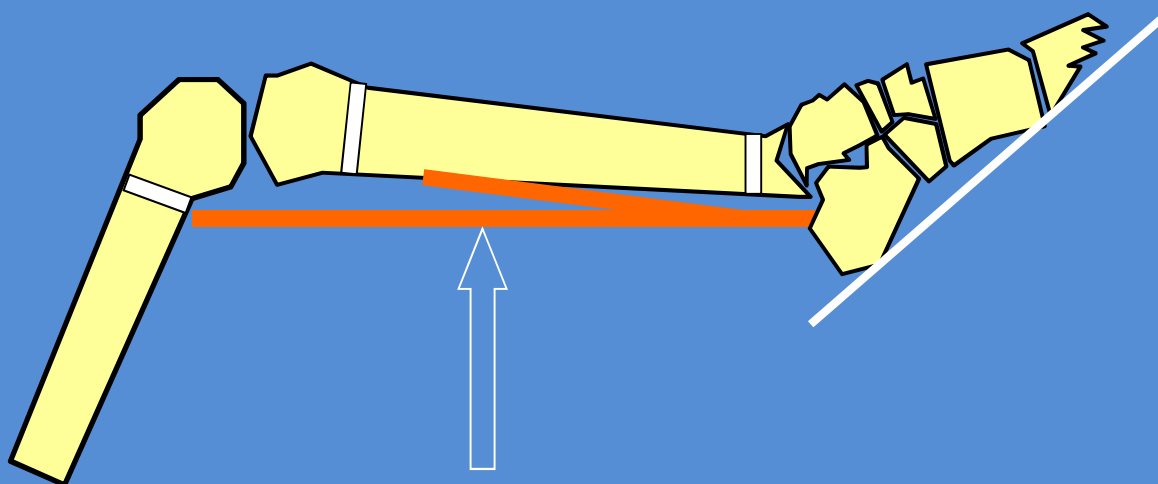








Intramuscular tenotomy



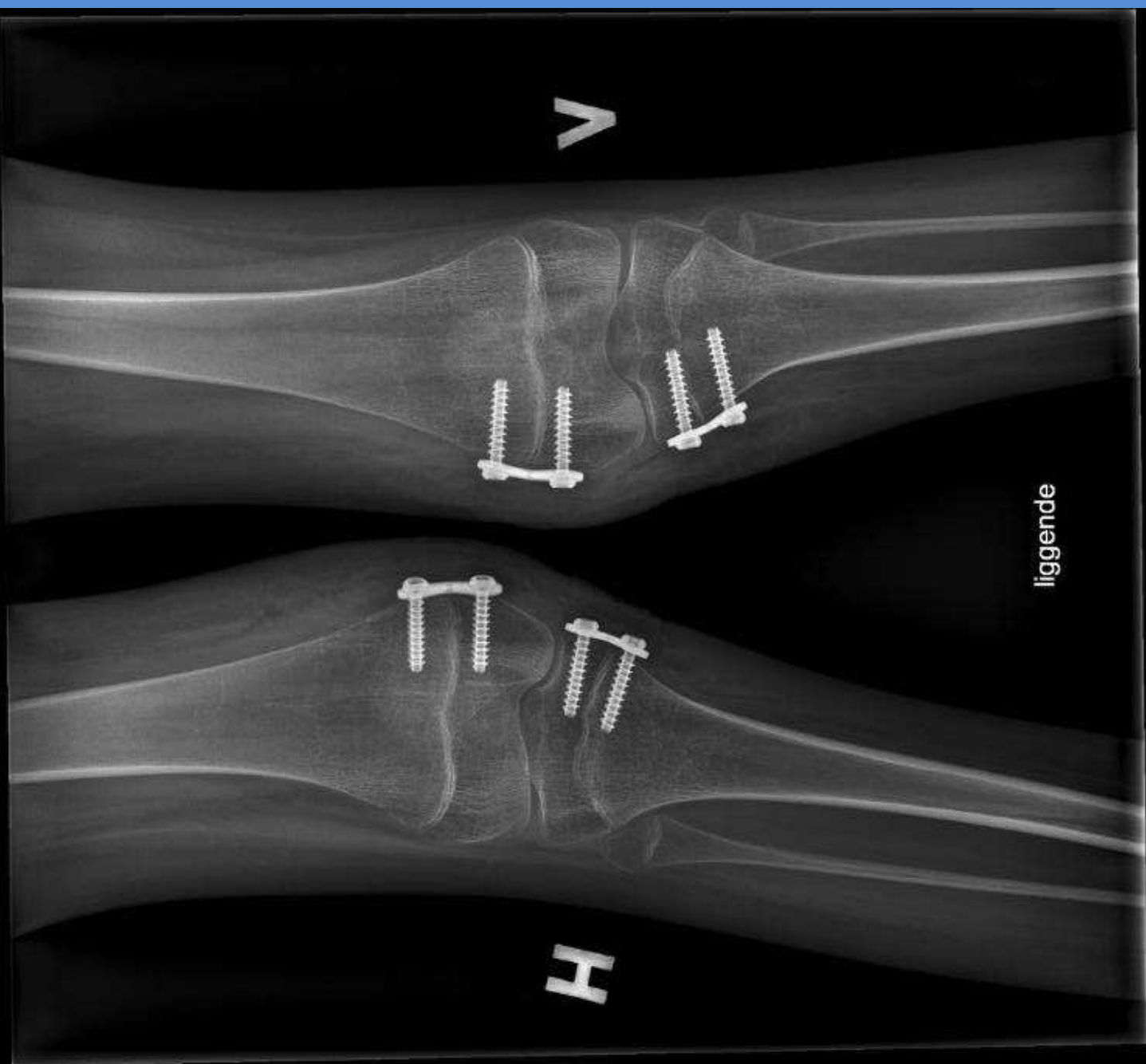

Skeletal Structure Pes Cavus Foot CMT 1

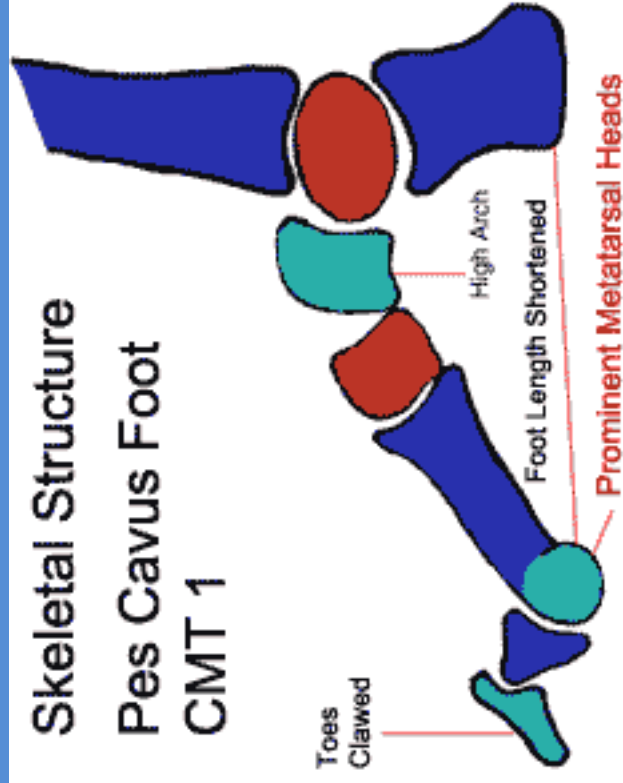

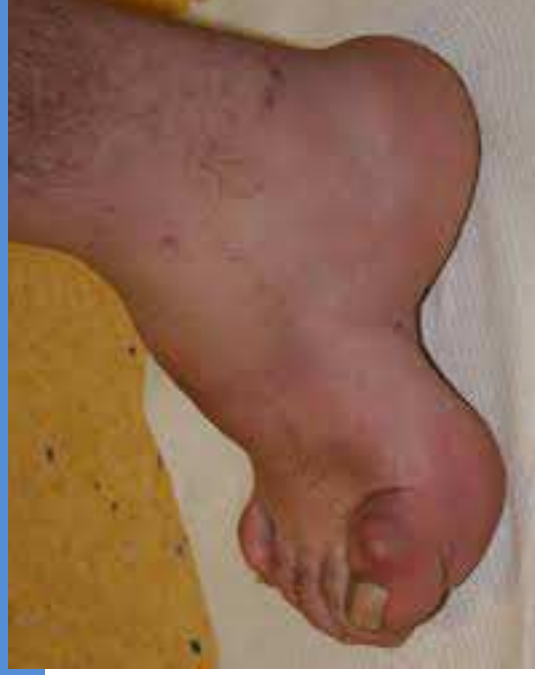

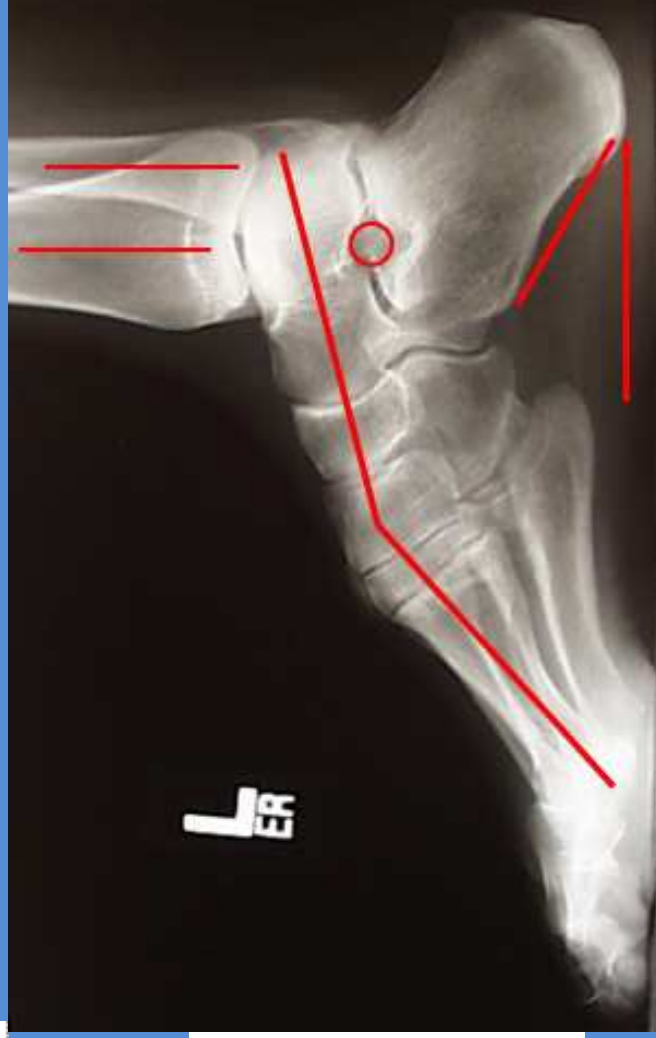

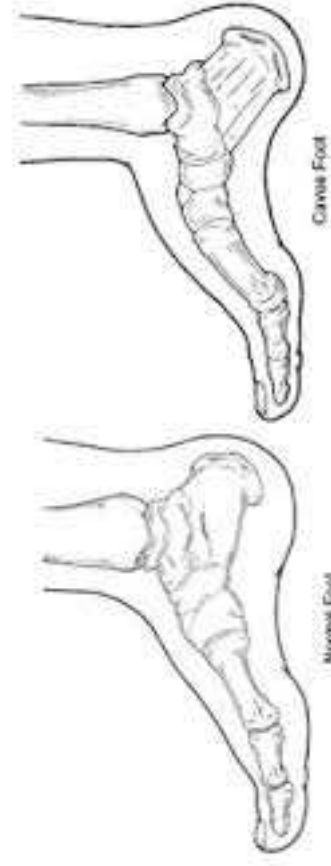

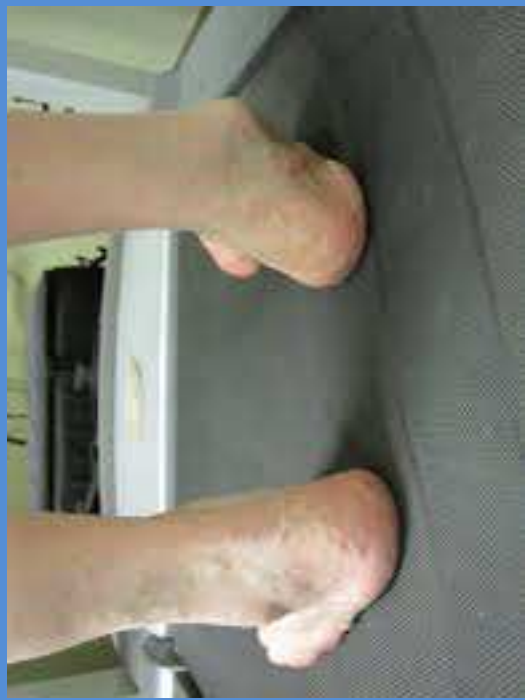

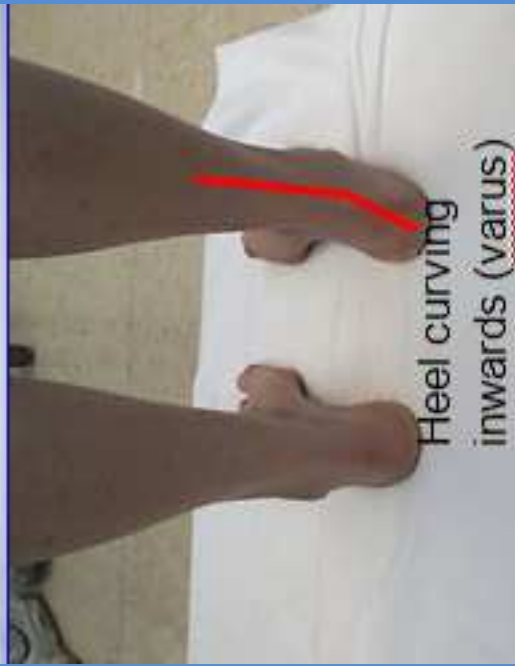

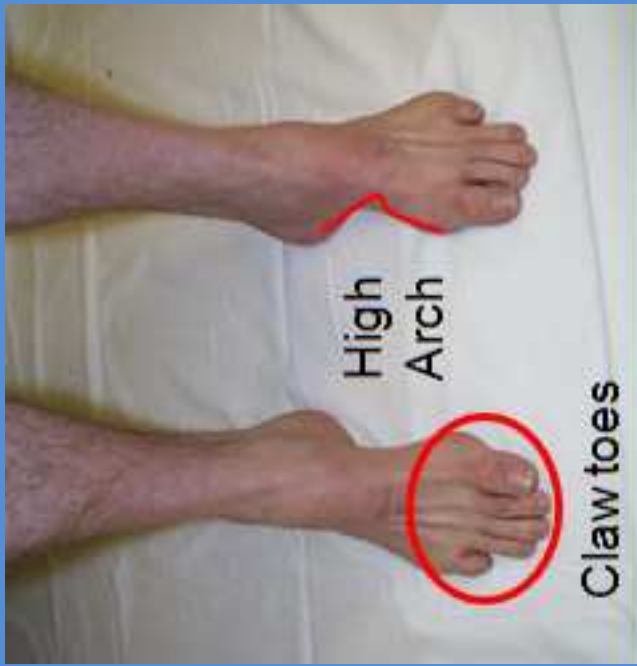

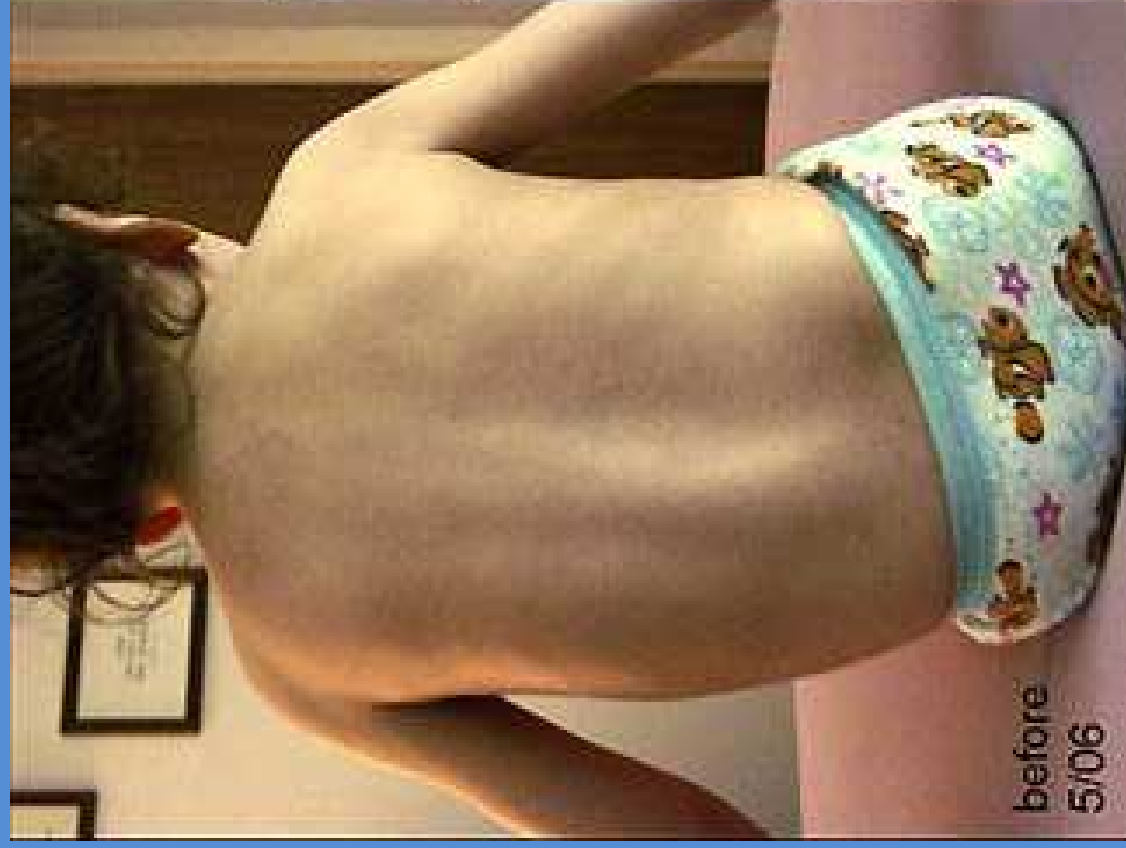

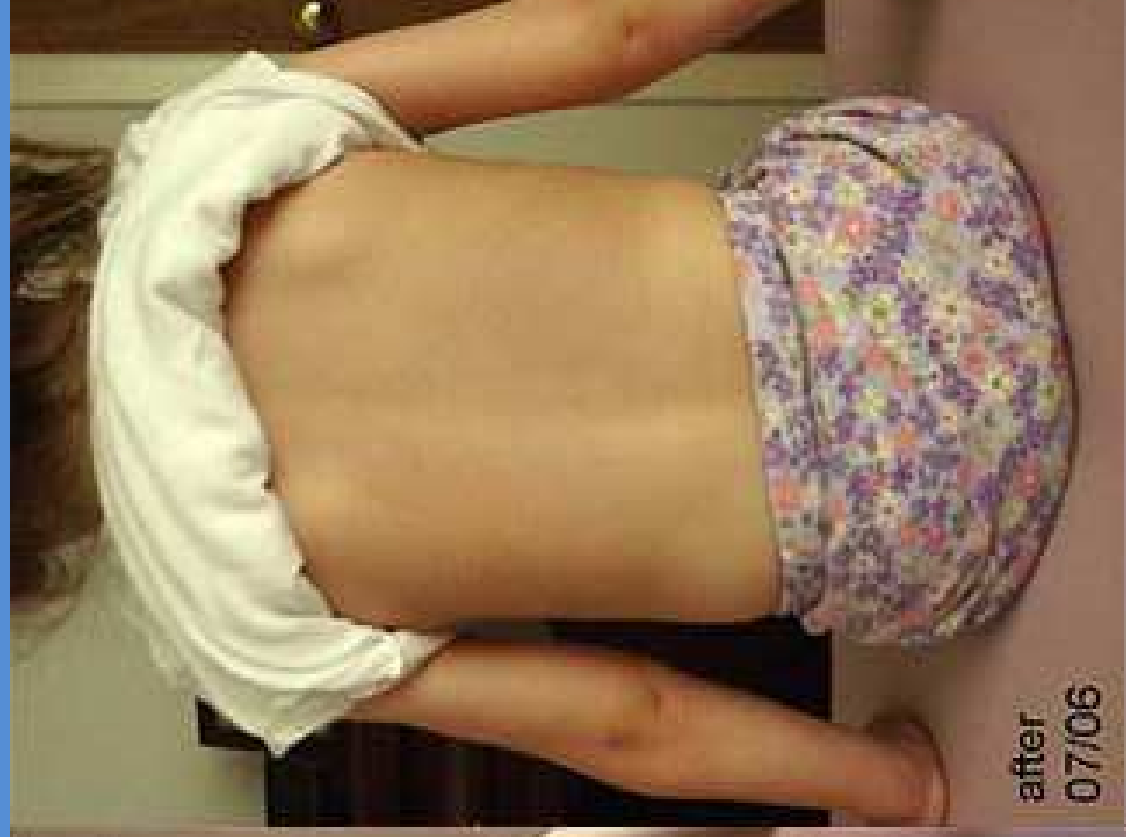

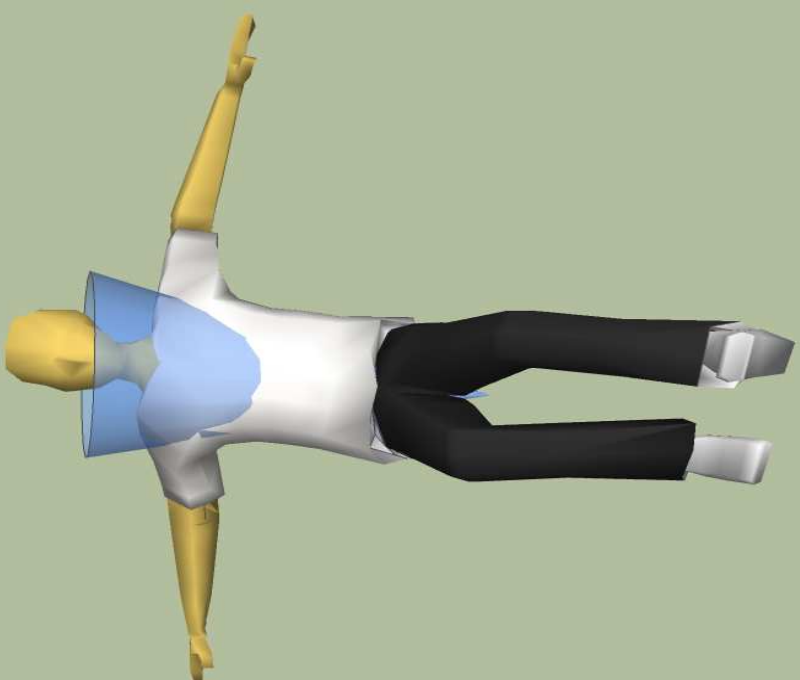

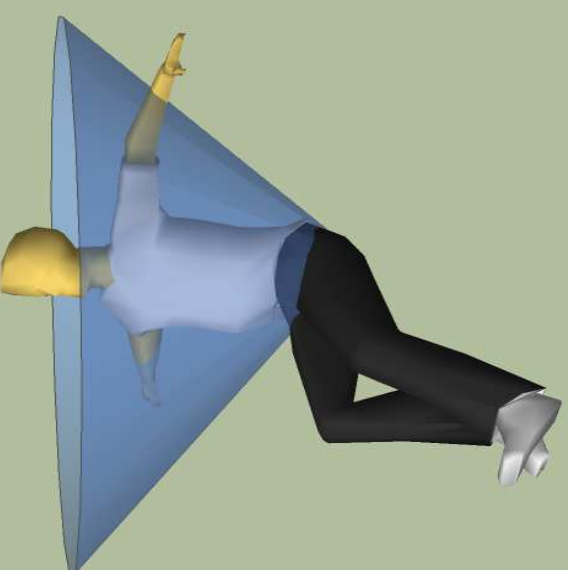

A



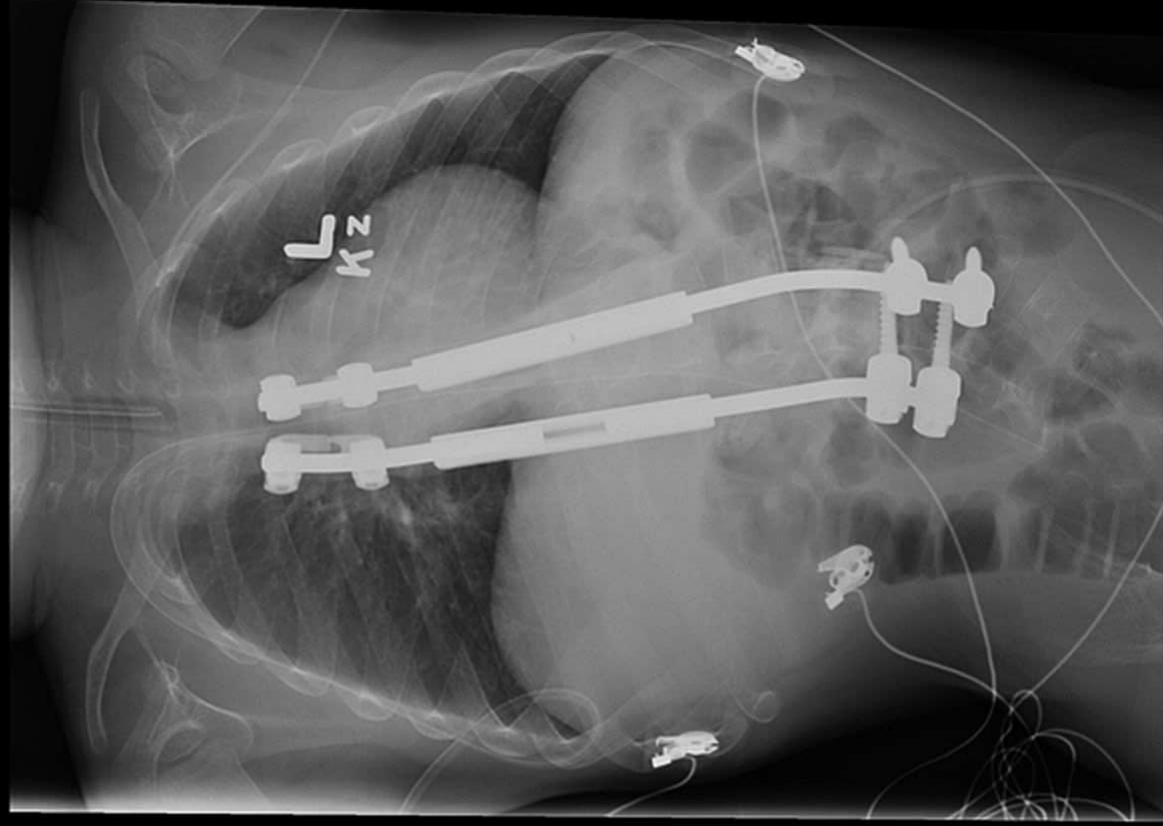

B

